HISTOPATHOLOGY SLIDES

1. Longitudinal section of teeth
2. Cross section of permanent teeth
3. Incremental lines of retzius
4. Enamel lamellae
5. Enamel tuft
6. Enamel spindle
7. Gnarled enamel
8. Dentino enamel junction
9. Dead tracts
10. Cemento enamel junction
11. Cellular cementum
12. A cellular cementum
13. Bud stage of tooth
14. Cap stage
15. Early bell stage
16. Advanced bell stage
17. Pulp stones
18. Ortho keratinized mucosa
19. Para keratinized mucosa
20. Non keratinized mucosa
21. Filiform papilla
22. Fungiform papilla
23. Circumvallate papilla
24. Serous acini
25. Mucous acini
26. Mixed acini
27. Ameloblastoma
28. Adenomatoid odontogenic tumor
29. Radicular cyst
30. Calcifying odontogenic tumor
31. Calcifying odontogenic cyst
32. Ameloblastic fibroma
33. Ameloblastic fibrodontoma
34. Epithelial dysplasia
35. Verrucous carcinoma
36. Oral sub mucous fibrosis
37. Squamous cell carcinoma
38. Malignant melanoma
39. Nevus
40. Paget disease
41. Fibrous dysplasia
42. Rhabdomyosarcoma
43. Neurofibroma
44. Dentigerous cyst
45. Odontogenic keratocyst
46. Lichenplanus
47. Osteosarcoma
48. Osteoblastoma
49. Salivary ductal carcinoma
50. Pleomorphic adenoma
51. Adenoid cystic carcinoma
52. Mucocele



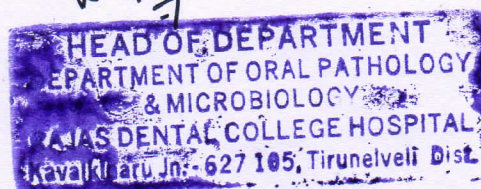

53. Mucoepidermoid carcinoma
54. Central giant cell granuloma
55. Cherubism
56. Peripheral giant cell granuloma
57. Pemphigoid
58. Oral submucous fibrosis
59. Basal cell carcinoma
60. Papiloma
61. Odontogenic myxoma

D. Singh

HEAD OF DEPARTMENT
DEPARTMENT OF ORAL PATHOLOGY
& MICROBIOLOGY
RAJAS DENTAL COLLEGE HOSPITAL
Kavalkinaru Jn. - 627 105, Tirunelveli Dist